

EMPOWERING PATIENTS TO HEAL THEMSELVES

ActiGraft transforms a patient's blood into an autologous clot that promotes the body's natural wound healing processes. ActiGraft is a more comfortable, more effective, more natural way to treat chronic wounds.

ActiGraft is effective on:

- Vascular Wounds
- Diabetic Foot Ulcers
- Pressure Injury Wounds
- Skin Tears
- Post-surgical Wounds

CASE STUDY

• 100% WOUND REDUCTION

• TOTAL HEALING IN 11 WEEKS

• 4 ACTIGRAFT APPLICATIONS

PATIENT:

67 year-old, paraplegic male.

PAST MEDICAL HISTORY:

DM2, Neuropathy, HTN, HPL, Anemic, OA.

LABS

Labs 5/30/14 - HbA1C 8.6, RBC 4.21, HGB/HCT 37, Platelet 92, PTT 22.9.

WOUND HISTORY:

- Diabetic Ulcer 2A right medial foot
- 89 week-old ulcer
- 2.60 cm² X 0.3 cm, draining small amounts of serous/ sanquinous
- ABI results for the affected leg = 0.90





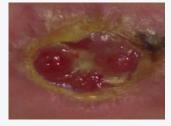

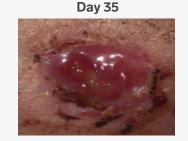



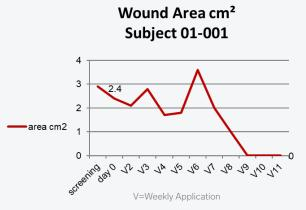

PAST TREATMENTS:

Wet-to-dry, foam, silver alginate, antibacterial agents, HBO.

OFFLOADING:

Wheel chair bound.

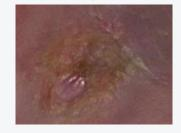

Day 77



CASE STUDY

• 100% WOUND REDUCTION

• TOTAL HEALING IN 11 WEEKS

• 4 ACTIGRAFT APPLICATIONS

PATIENT:

77 year-old, white male.

PAST MEDICAL HISTORY:

DM2, Neuropathy, PVD, Gout, Afib, HTN, HPL, OA, History of smoking/15 pack years.

LABS

HbA1C 9.7, WBC 10.8, RBC 3.61, HgB/HCT 10.3/31.7,MCV 79.8, MCH 25.8, RDW 19.8, PT 14.7.

WOUND HISTORY:

- Diabetic Ulcer 2A right medial foot, onset
- 30 week-old ulcer
- 3.96 cm2 X 0.5 cm, moderate amounts of serous/ sanquinous drainage
- ABI results for the affected leg = 1.11

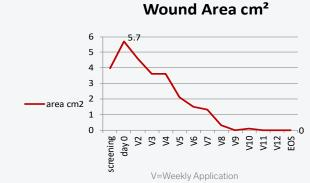

PAST TREATMENTS:

Wet-to-dry, foam, silver alginate, Anbx agents, HBO, skin graft, skin substitute, regular surgical debridement.

OFFLOADING:

Boot, TTC.

ACTIGRAFT TREATMENT PROGRESSION:

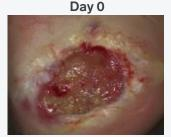

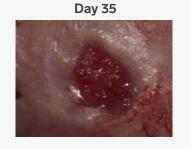

Day 78

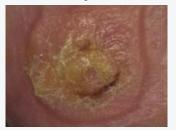

To learn more about ActiGraft, please visit www.reddressmedical.com.



RedDress USA 822 A1A North, Ste 310 Ponte Vedra Beach, FL 32082 Tel.: +1.800.674.9615 Fax: +1.800.561.8127